

PICTORIAL ESSAY



Lymphangioma Circumscriptum of Vulva Successfully Treated with Vulvectomy

Mamta Singh¹ · Madhu Jain¹

Received: 2 March 2020 / Accepted: 21 October 2020 / Published online: 19 November 2020 © Federation of Obstetric & Gynecological Societies of India 2020

Lymphangioma circumscriptum (LC) is a benign disease of the lymph ducts, usually manifest as small groups of cutaneous vesiculopapular lesions, and may gradually increase numbers and size to form gross lesions as in our case (Fig. 1).

A 25-year-old married woman had itching and burning sensation over vulva along with multiple vesicular lesions for 1 month. Patient also had primary amenorrhoea and history of vaginoplasty 3 years back. Local examination: multiple small, colourless, vesicular lesions containing clear fluid found over the labia majora. Histopathology (Figs. 2, 3) revealed features of LC. Vulvectomy was done. Immunohistochemistry further confirmed the diagnosis. Patient is improved and is in follow-up without any recurrence, and she is doing well.

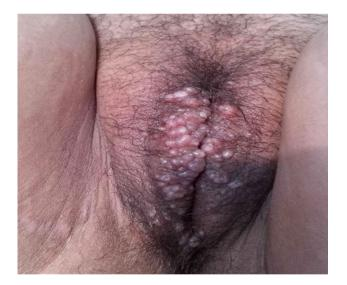

Fig. 1 Pre-operative picture of vulva showing multiple fluid filled vesicles

Dr. Mamta Singh is Associate Professor, Department of Obstetrics and Gynaecology, Institute of Medical Sciences, BHU, Varanasi, India; Madhu Jain is Professor and Ex. HOD, Department of Obstetrics and Gynaecology, IMS, BHU, Varanasi, India.

Mamta Singh dr.mamta.rajan@gmail.com

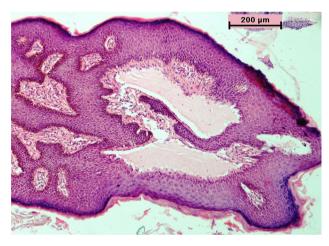

Fig. 2 Histopathology revealed large, irregular, cystic dilatation of lymphatic channels in the dermis which contained proteinaceous fluid and red cells

¹ Department of Obstetrics-Gynaecology, Institute of Medical Sciences, BHU, Varanasi 221005, India

Fig. 3 Histopathological picture of LC showing lymphatic gland dilatation

Publisher's Note Springer Nature remains neutral with regard to jurisdictional claims in published maps and institutional affiliations.

About the Author



Dr. Mamta Singh is working as an Associate Professor in the department of Obstetrics and Gynaecology, IMS, BHU, Varanasi. She has done MBBS (2005) from MLN medical college Allahabad and MD from MLB medical college Jhansi in 2010. She has fellowship in minimal access surgery (FMAS). Her area of interest includes high-risk pregnancy, teaching and research work. She has presented various paper and posters in FOGSI conferences. She is actively involved in academic and educational pro-

grams of the hospital. She has served as Treasurer and joint secretary for Varanasi Obs-Gyn society. At present she is the scientific secretary of VOGS.

206