PICTORIAL ESSAY





Nightmare at MTP: Scar Ectopic

Arun Harishchandra Nayak¹ · Manali Parmar²

Received: 21 April 2023 / Accepted: 28 May 2023 / Published online: 18 July 2023 © Federation of Obstetric & Gynecological Societies of India 2023

Twenty-eight years, gravida-3 para-2 with two and half month's amenorrhea with previous two LSCS with USG report (Figs. 1, 2, and 3) showing 11 weeks single intrauterine pregnancy presented for MTP.

MTP was started under GA. As soon as dilator was introduced, profuse bleeding started. Quickly evacuation was attempted, and POCs were evacuated as much as possible. Though, the bleeding had reduced, there was persistent and significant trickle. Uterine massage was given along with oxytocin drip and intramuscular carboprost. The patient still had blood trickling out, and USG showed collection of clots in lower part of uterus. Thinking it could be due to incomplete evacuation, another attempt at curettage resulted in torrential bleeding again, and bleeding reduced after curette was removed. Uterine packing was done with

condom catheter but bleeding persisted. Hence, decision for laparotomy with SOS hysterectomy was taken. On opening abdomen, uterus was almost normal size with lower segment ballooned suggestive of scar pregnancy (Figs. 4 and 5). Total hysterectomy (Fig. 6) was done, and the patient was given three packed cells transfusion. Postoperative recovery was uneventful.

On retrospective evaluation of USG reports, pregnancy was seen in the lower uterine segment with thinning of myometrium. Hence, it is important to keep in mind possibility of scar ectopic in cases of previous LSCS even when USG report is given as intrauterine pregnancy.

Dr. Arun Harishchandra Nayak, MS, DGO, MBBS, Professor and Head, Department of Obstetrics & Gynecology, LTMMC & GH, Sion, Mumbai, Maharashtra, India. Dr. Manali Parmar, MD, DGO, MBBS, Consulting Gynecologist at Diamond Hospital Bhandup.

² Diamond Hospital, Bhandup, Mumbai, India



Arun Harishchandra Nayak drarunjogi@gmail.com

Department of Obstetrics and Gynecology, Lokmanya Tilak Municipal Medical College and General Hospital, Sion, Mumbai 400022, India

Nightmare at MTP: Scar Ectopic 183

Fig. 1 USG showing intrauterine gestational sac in lower uterine segment

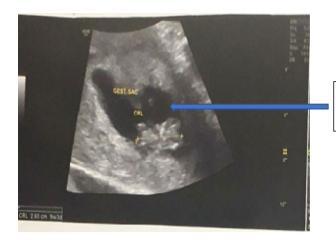

USG showing intrauterine gestational sac in lower uterine segment

Fig. 2 USG showing gestational sac implanted near lower uterine segment cesarean scar site

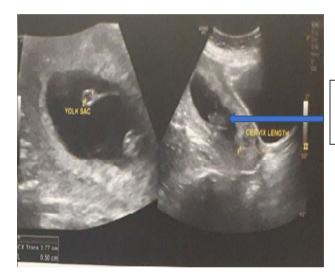

USG showing gestational sac implanted near lower uterine segment caesarean scar site

Fig. 3 Ultrasonography showing single live intrauterine gestation

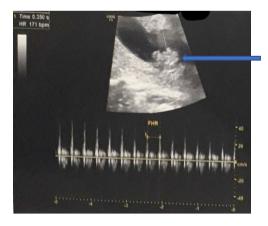

USG showing single live intrauterine gestation



A. H. Nayak and M. Parmar

Fig. 4 Intraoperative picture of uterus showing thinned out lower uterine segment

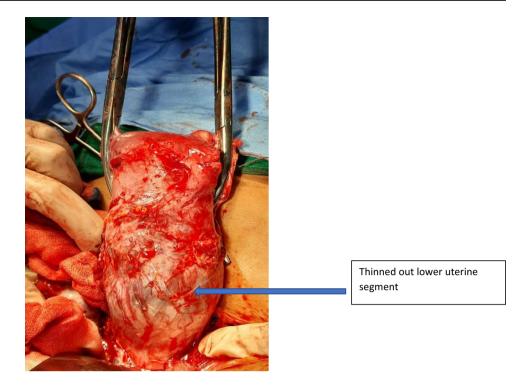

Fig. 5 Post-hysterectomy specimen showing scar ectopic pregnancy

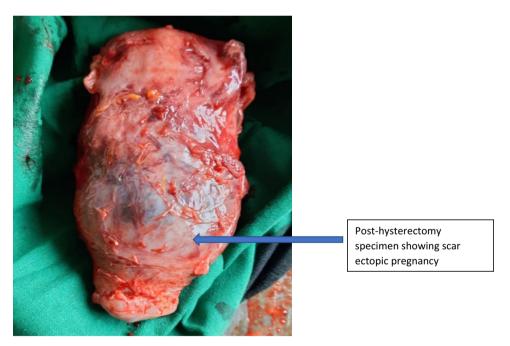



Fig. 6 Cut section of post-hysterectomy specimen showing ballooning of lower uterine segment with blood clots

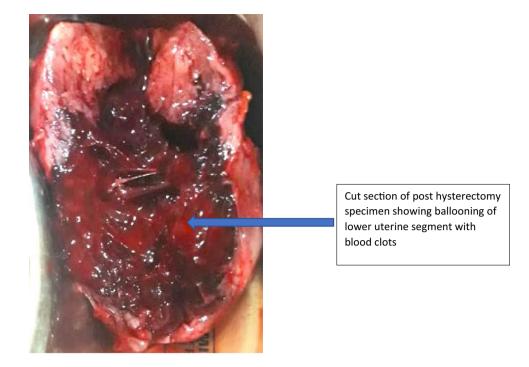

Publisher's Note Springer Nature remains neutral with regard to jurisdictional claims in published maps and institutional affiliations.

