



J Obstet Gynecol India Vol. 58, No. 2: March/April 2008 pg 159-160

Case Report

An unusual case of pregnancy detected incidentally following hysterosalpingogram presenting as a filling defect

Halder Atin, Mukharjee Goutam, Ghosh Roy Samir, Halder Saswati, Das GB

Department of Obstetrics and Gynaecology, North Bengal Medical College and Hospital, P.O. Sushrutanagar - 734432.

Key words: hysterosalpingogram, pregnancy, infertility

Introduction

Pregnancy can occur unexpectedly in an infertile woman.

Case report

A 29 year old woman married for 9 years, came with secondary infertility. She had a history of spontaneous conception in 2002 which ended in missed abortion at around 8 weeks of gestation needing dilatation and curettage in a private hospital. There was no suggestive family or personal history. Husband was apparently healthy and his seminogram revealed no abnormality. She had regular 28-30 days cycle with average flow and mild dysmenorrhea.

Routine blood examination was within normal limits. Initial endocrine workup showed mild hyperprolactinemia (serum prolactin: 44.2 ng/mL) and mild hypothyroidism (TSH 5.03 iu/mL). She was treated with bromocriptin and thyroxine. After three months of

Paper received on 18/07/2005; accepted on 07/02/2006

Correspondence:
Dr. Atin Halder
Department of Obstetrics and Gynaecology
North Bengal Medical Collage
P. O. Sushrutanagar - 734432
Tel. 9434171643, 0353 2526053 (R)

treatment her prolactin and TSH levels dropped down to near normal.

A hysterosalpingogram (HSG) was advised after the next period and was done on 22^{nd} Otober, 2003 after 3 days of cessation of menstruation. Report showed a filling defect near the fundus of the uterus encroaching more on to the right cornu (Figure 1). However both the tubes were patent and there was free spillage of dye on both sides. In order to find out the exact nature of the filling defect a transvaginal sonography (TVS) was done on 25^{th} October, 2003.

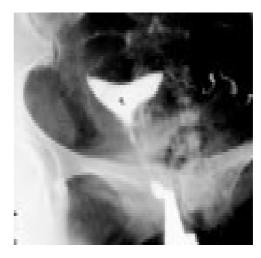

Figure 1. Hysterosalpingogram showing filling defect near the right cornual region.

To our utter surprise, the vaginal sonography reported the uterine filling defect as a 6 weeks gestational sac. On explaining the fetal risk due to radiation exposure and to teratogenic iodine containing contrast medium the patient consented to pregnancy termination which was done by 600 mg mifepristone orally followed 24 hours later by 600 µg misoprostol vaginally. Complete evacuation was confirmed by sonography after 11 days.

Discussion

HSG is one of the basic investigations in the management of infertility. The investigation of a case of persisting infertility can never be said to be complete without HSG ¹. In addition to determining whether the tubes are open or blocked the test can reveal the presence of polyps, fibroid tumor or scar tissue².

Presence of pregnancy came as a shocking news to us as well as to the infertile couple. On retrospection and close enquiry with the patient it appears that the patient conceived spontaneously in the previous cycle, may be due to correction of endocrine problems. The three days of bleeding, which was more scanty than her usual flow, was actually implantation bleeding which she mistook as normal menstruation. Thus the developing fetus was inadvertently exposed not only to radiation but also to teratogenic iodine containing contrast medium. On explanation about the risk to the developing fetus the couple consented for the termination of pregnancy.

Conclusion

This case has been presented because of its rare occurrence. It should be an eye opener to all doctors concerned with infertility management. We wonder whether it is justified to ask the couple to use contraception in the cycle before HSG or a pregnancy test should be routinely done before HSG to avoid this kind of disaster.

References

- Tindall VR. Jeffcoate's Principles of Gynecology. 5th edn. London, Butterworths, 1987:578-96.
- Turkington C, Alper MM. The encyclopedia of fertility and infertility. 1st edn. New Delhi, Viva Books. 2004:120-1.